

Surveys : vertebroplasty Cements illustration movies

1) Cement movie 1 Percutaneous vertebroplasty with composite cements (Cortoss®-Orthovita).

Treatment of an osteoporotic compression fracture.

Film 1



Movie screenshots :



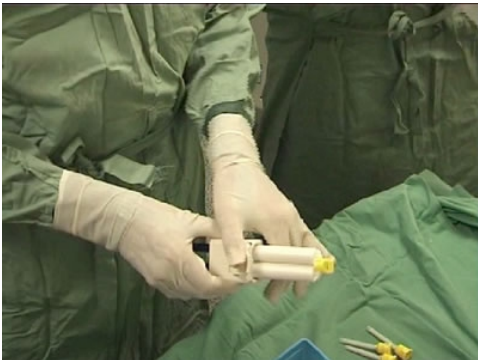

Preparaon of the delivery gun with the two-paste cartridge.



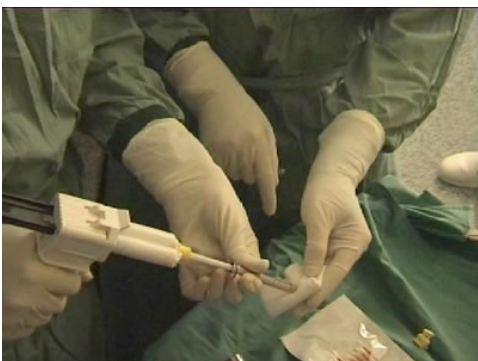

Filling of the syringes with Cortoss®.



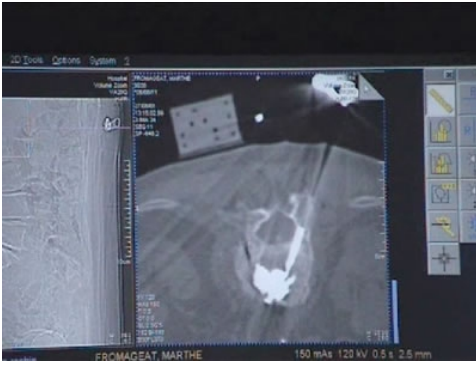

Axial CT. Distribution of the cement inside the vertebral body.

2) Cement movie 2 : Percutaneous vertebroplasty with Calcium Phosphate Cement (Norian® SRS).

Treatment of a recent burst fracture.

Film 2



Movie screen shots :



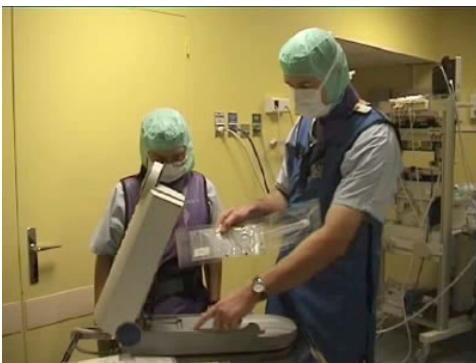

The mixing device for Norian®.



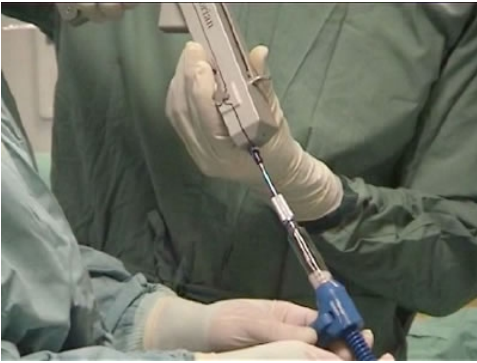

Introduction of Norian® inside the injection set (Cemento®).



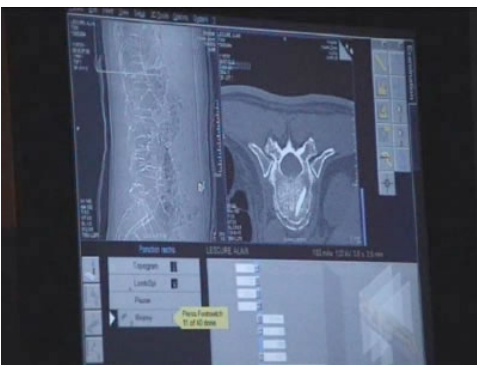

CT control of the vertebroplasty procedure.