

Demonstration movies

1) Movie 1 : Adrenal biopsy posterior pathway on supine position

Play movie Description : This movie illustrates a biopsy of the left adrenal gland, posterior route with patient placed in a prone position on the CT table. In order to avoid pleural injury which could lead to pneumothorax the posterior approach (prone position) is used with a 15 to 20 degree oblique pathway by inclination of the CT gantry.



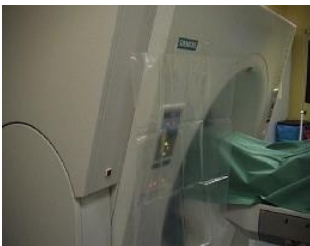

Fig 54: CT gantry tilted



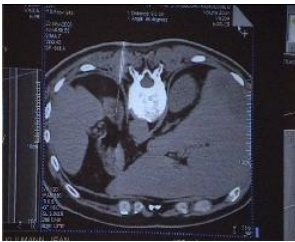

Fig 55:CT pathway, biopsy of the left adrenal gland, posterior approach

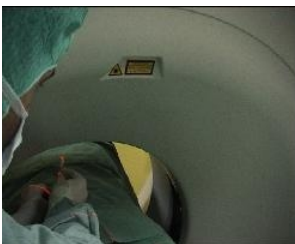

Fig 56: biopsy of the left adrenal gland, posterior approach



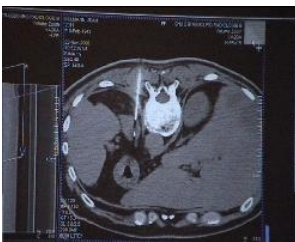

Fig 57: CT control, biopsy

2) **Movie 2 : Adrenal biopsy posterior pathway on lateral position**

Play movie (Divx mepg4 - .AVI)

Be careful this is a high quality 720*576 27 Mo Divx-MEPG4 AVI movie , the DIVX video Codec Version = or > to 4.1.00.3917 are required , high speed internet connection > 50-100 ko/sec (Cable modem, 2* ISDN, T1, T3) required

Description : This movie illustrates a biopsy of the of the left adrenal gland, posterior way with patient placed on the left side on the CT table.



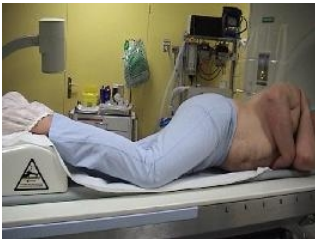

Fig 58: Patient placed on the left side on the CT table



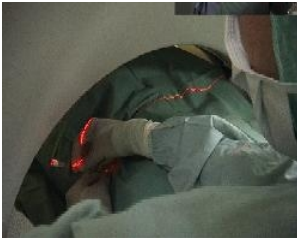

Fig 59: Posterior way with patient placed on the left side